Peripheral Arterial Studies in the Upper Extremity

for

Clinical Approach to Vascular Ultrasound and Registered Physician in Vascular Interpretation (RPVI) Prep Course

Ido Weinberg, MD FSVM RPVI Associate Professor of Medicine Harvard Medical School Medical Director, VASCORE Massachusetts General Hospital

Disclosures

• Consultant – Magneto Thrombectomy Solutions

Upper extremity arterial anatomy
Normal

Pulse Volume Recordings and Segmental Pressures

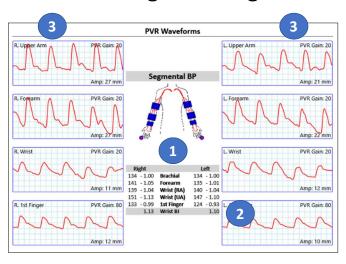

Finger photoplethysmography

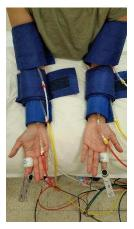

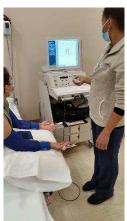

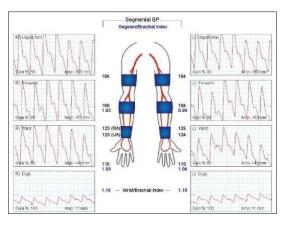

Duplex ultrasonography – Positioning is Key

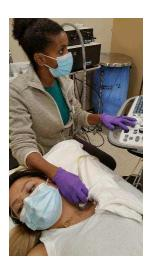

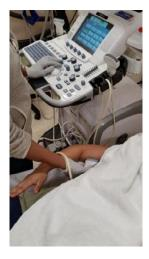

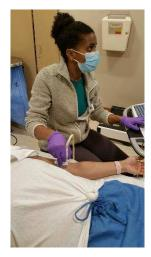

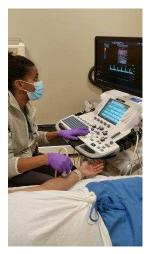

Normal Upper Extremity Arterial DUS:

Subclavian artery – Evaluation and challenges

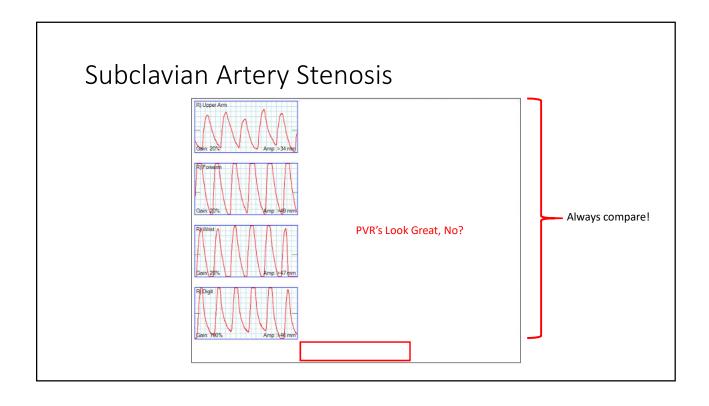

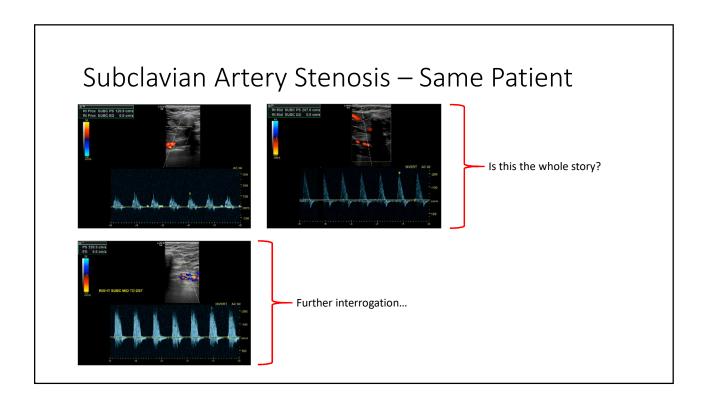

Subclavian Artery Stenosis – Compare to the Contralateral Side!

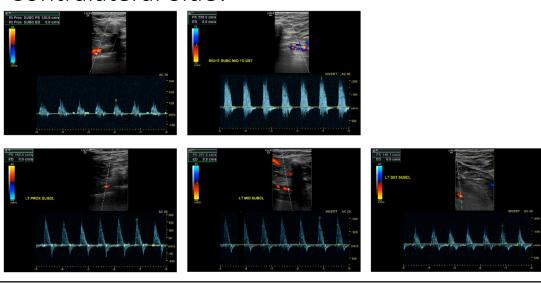

Reversed Vertebral Artery Flow Can Suggest Subclavian Artery Stenosis

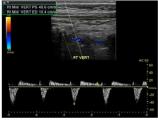

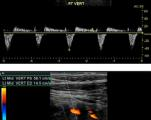

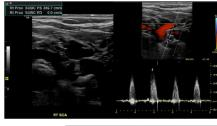

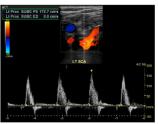

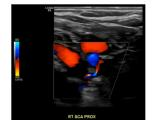

Arterial Occlusion

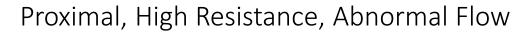

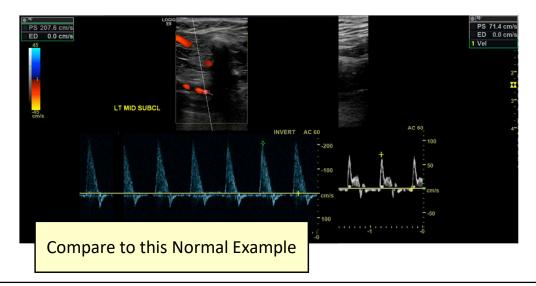

Often Thrombus is Visible

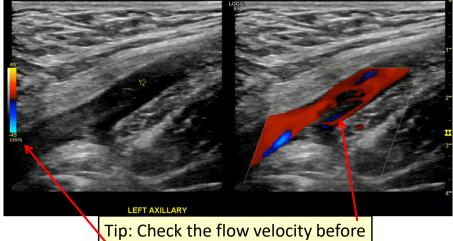

Tip: Check the flow velocity before determining flow voids...

Beyond Grayscale and Color-Flow. Assess Flow Pattern

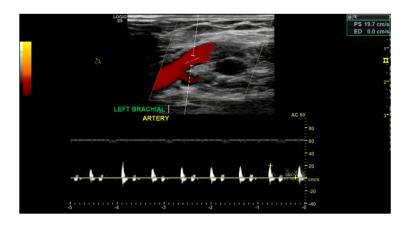

CINI Loops are Very Useful

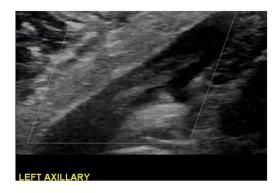

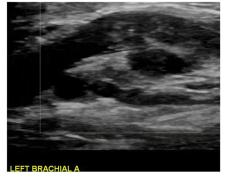

Confirm Occlusion: Optimize Velocity Scale and Utilize Power Doppler

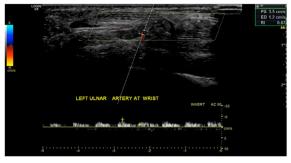

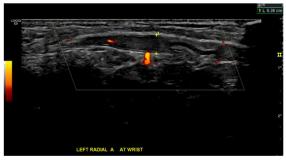

Fibromuscular dysplasia

Aneurysms and pseudoaneurysms

Patient Experiences Pain After Angioplasty

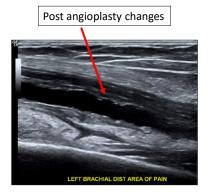

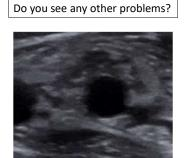

Upper Extremity – Post Angioplasty Dissection

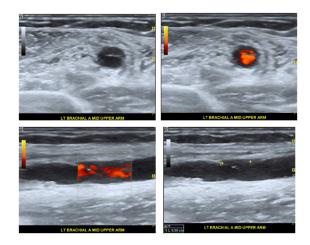

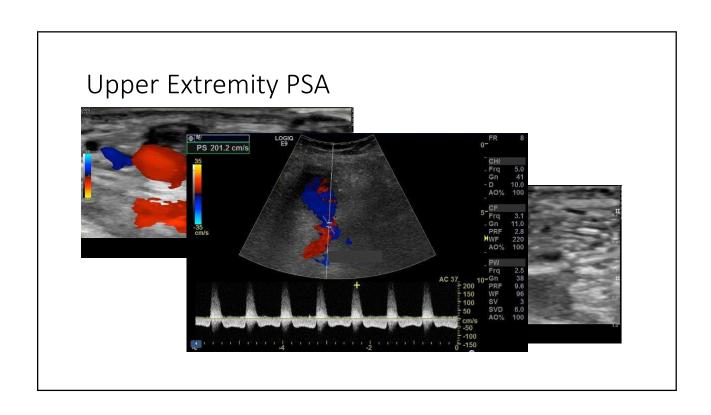

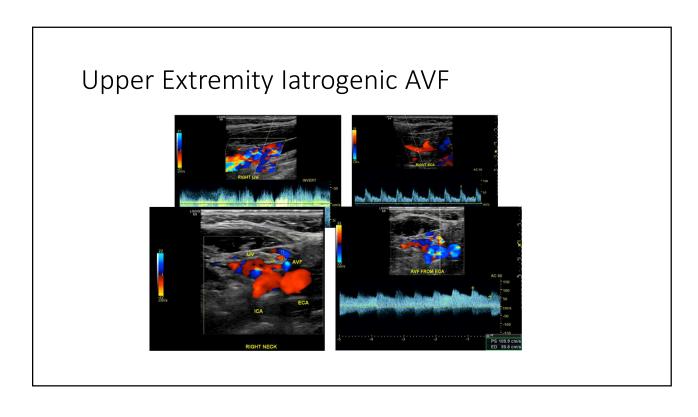

Thoracic outlet syndrome Evaluation

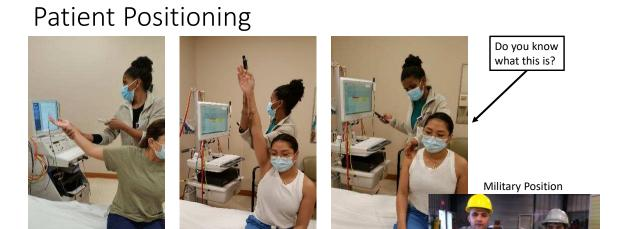

Flow May be Normal At Rest, Become (More) Abnormal with Arm Positioning:

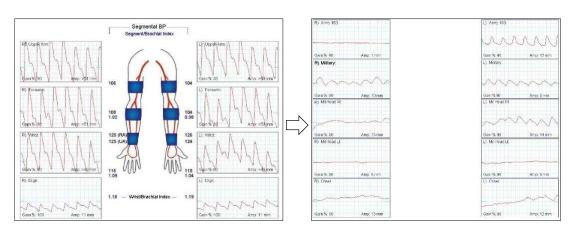

Vasospastic Condition Evaluation

Cold Immersion and Rewarming



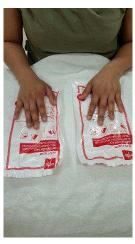

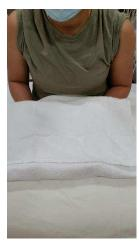

Reversible Vasoconstriction with Rewarming:



Fixed, Blunted, Finger Waveforms:

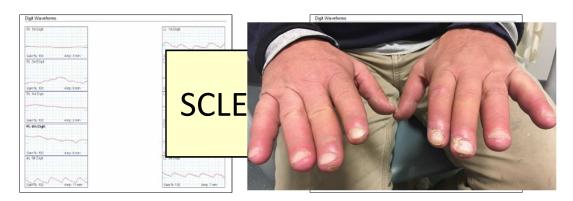

Summary

- Vascular laboratory evaluation of upper extremity arteries includes physiological studies and duplex ultrasonography
- Maneuvers are central to patient evaluation:
 - Thoracic outlet
 - Temperature
- As always, clinical correlation is key. Images cannot stand on their own (e.g. subclavian artery evaluation)
- Communication with the vascular laboratory is crucial (e.g. when you are looking for a procedural complication)